# Atraumatic Acute Compartment Syndrome of Forearm Following Artificial Mehndi (Henna) Dermatitis – A Rare Case Report

### ABHINAV SINHA<sup>1</sup>, LAKSHAY GOEL<sup>2</sup>, RAHUL RANJAN<sup>3</sup>, SAHIL GABA<sup>4</sup>, ARVIND KUMAR<sup>5</sup>

## ABSTRACT

Orthopaedics Section

Atraumatic compartment syndrome of the forearm is a rare entity. There are several papers available in the literature on the adverse effects of mehndi application; however Acute Compartment Syndrome (ACS) following mehndi application has never been reported. We present the case of a 25-year-old female, who presented with sudden onset swelling and pain in the left forearm. The patient had applied mehndi all over her left palm and forearm just two days prior to presentation. The patient had stretch pain and other clinical features suggestive of compartment syndrome of forearm and was hence taken up for an emergency fasciotomy. The fasciotomy wound healed without skin grafting and the patient achieved near normal range of movement of the affected elbow, wrist and fingers.

# **CASE REPORT**

A 25-year-old female presented to Orthopaedic Emergency with sudden onset of swelling and pain in the left forearm of six hours duration. Pain was disproportionate to the swelling and continuously increasing. There was no history of trauma or fever. The patient had artificial henna applied all over her left palm and forearm, as she had been to a wedding just two days prior to presentation. On detailed history, the patient stated that she had a minor superficial cut (incised wound) over her wrist (volar aspect) due to a broken glass (bangle) just two days prior to application of mehndi. There was no significant past medical history and no history of allergic reaction to henna in the past.

The physical examination of the forearm revealed it to be firm and oedematous, and tender on palpation. There was a superficial cut wound on the volar crease of wrist. The local temperature however was not raised. Wound that was present on the volar aspect of wrist appeared in healing phase and there were no signs of inflammation around the wound. The mid forearm circumference was 2 cm larger than the right side. The patient kept her wrist in a flexed attitude and passive dorsiflexion of wrist and fingers was painful. Paraesthesia was present in the median nerve distribution and 2-point discrimination was increased in comparison to right palm. However, the radial pulse was palpable (albeit weak in comparison to opposite side) and capillary refill was nearly three seconds. Distal oxygen saturation was recordable in all fingers and was fluctuating between 97-99%.

Her initial laboratory evaluation showed a total leucocyte count of  $0.5 \times 10^9$ /l and a C-Reactive Protein (CRP) of 11.1mg/l. ESR and

### Keywords: Fasciotomy, Hypersensitivity, Nerve decompression

coagulation profile were normal. X-Rays of wrist, forearm and arm were normal. Venous and arterial duplex ultrasound studies of the extremity were performed. The arterial duplex demonstrated no evidence of arterial thrombosis, stenosis, or occlusion. The venous study showed normal flow and compressibility with continuous waveforms. Informed written consent was obtained from the patient for reporting this case.

As the clinical picture was consistent with ACS, the patient underwent immediate fasciotomy of the forearm. A single incision volar fasciotomy was done as only the volar compartment appeared involved. Median nerve decompression was also done in the carpal tunnel. Flexor muscles appeared to bulge during the fasciotomy, but fortunately were pink and contractile. Intraoperative wound cultures were taken, which were sterile. Postoperative period was uneventful. Daily aseptic dressings were done and empirical antibiotics were prescribed. There was no sign of infection in the wound during recovery period. Secondary closure was achieved using serial tightening of a silicon vascular loop applied at the margins of the fasciotomy [Table/Fig-1].

Gentle passive and active assisted range of motion exercises of elbow, wrist, and fingers were started in the first few days after fasciotomy even before wound closure. Once the wound healed and pain reduced, the intensity of physiotherapy was increased with a focus on muscle strengthening and regaining joint motion (especially of wrist and fingers). Patch test for dermatitis was done, which came out to be positive. Fexofenadine (oral anti-allergic) was started on first postoperative day. At final follow up, elbow, wrist and hand function was good with near normal range of motion

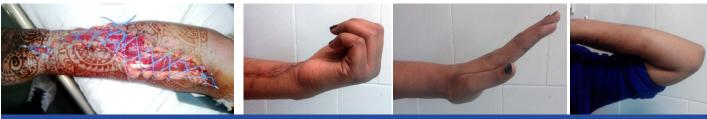

[Table/Fig-1]: Showing fasciotomy incision along with vascular loop that was gradually tighten to close the wound. Decorated tattoo of mehndi can be very well marked in this figure. [Table/Fig-2a-c]: Showing range of movement at wrist and elbow after healing of the fasciotomy wound. (Images from left to right)

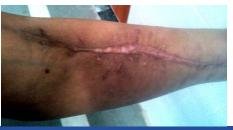

[Table/Fig-3]: Showing healed fasciotomy scar.

Common causes	Fractures (closed/open) (overall most common cause) Tibial diaphyseal (most common) Distal radius (2nd most common) Forearm bones diaphyseal Ankle fracture, Pilon fracture, etc., Soft tissue injury (Crush injury)
Rare causes	Arterial injury Snake bite Rhabdomyolysis Burns Fluid extravasation (after IV cannulation or arthroscopy) Infection (e.g., Acute osteomyelitis) Exercise induced Nephrotic syndrome Drug/Alcohol abuse/Coma Post ischemia (revascularization injury) Rupture Baker cyst Vasculitis

[Table/Fig-4]: Common and uncommon causes of ACS.

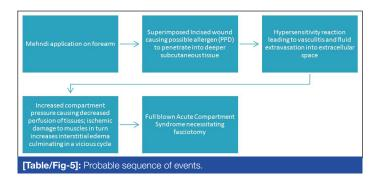

[Table/Fig-2a-c], the wound had healed with secondary intention without the use of any graft [Table/Fig-3]. There was no residual nerve dysfunction.

#### DISCUSSION

ACS is an Orthopaedic Emergency that develops when the pressure within a closed fascial space rises to the point that it compromises the perfusion to that compartment [1]. It is typically associated with high energy trauma, commonly occurring as a result of long bone fractures or severe crush injury. Atraumatic compartment syndrome is uncommon [2]. The common atraumatic aetiologies for ACS include recreational drug use, intravenous infiltration injuries, snake envenomation, infections etc., [2]. There is no case report in the available literature showing application of mehndi (henna) leading to forearm compartment syndrome. [Table/Fig-4] enlists the common and uncommon causes of ACS.

Application of mehndi or henna over palm and forearm is a common practice among women, especially on weddings and certain festivals. It is widely used in Indian subcontinent and now its use has also spread to the west. Although, several skin reactions occurring as a consequence of additives of artificial henna have been reported in the literatures [3-9], but there are no published reports of severe reaction leading to compartment syndrome endangering the involved limb. We report the case of a compartment syndrome of forearm resulting from a minor skin puncture wound and subsequent artificial mehndi application.

ACS is primarily a clinical diagnosis. The signs associated with compartment syndrome have traditionally been referred to as the

'Five 'P's", namely pain, pallor, paraesthesia, pulselessness and pain with passive stretch of muscles [10]. Pulselessness is regarded as a late finding and does not always accompany compartment syndrome [10]. If a limb is pulseless, it means that the diagnosis has been delayed and the result will be poor even after fasciotomy [11]. Several theories have been proposed regarding the pathophysiology of ACS [12]. The arteriovenous gradient theory is arguably the most popular. It states that, the increasing tissue pressure eventually leads to decreased tissue perfusion. Muscle ischemia resulting from decreased oxygen delivery, eventually progresses to muscle death. Over time the muscle is replaced with dense fibrous tissue, which results in limb contracture [1].

Natural Mehndi or henna dye is prepared by grinding the fresh leaves of a plant, Lawsonia inermis. The resulting brown dye is extensively used as decorative skin paint, for nail colouring and as hair dye and conditioner. The use of this natural cosmetic is a common tradition in India. For instance, wedding ceremonies in many parts of the country would be incomplete without the ritual of creating intricate designs on the hands and feet of the bride with henna. Allergic reaction to pure Henna is rare. Henna is commonly mixed with para-Phenylenediamine (PPD), also known as black henna. PPD condenses the dark colour, speeds up the colouring process and makes the patterns last longer [3,4]. PPD is known to be a potent skin and respiratory tract sensitizer and believed to cause allergic contact dermatitis, a type IV delayed hypersensitivity reaction [5,6]. PPD has also been known to cause severe vesicular erythema multiforme like reaction, bullous contact dermatitis, post inflammatory hypo or hyperpigmentation, lichenoid reaction, keloid formation etc., [7-9]. However, these are relatively innocuous. The probable cause of such a severe reaction in our patient was likely due to the cut wound, which allowed the allergen (PPD) to gain access to deeper tissues, coupled with hypersensitivity to PPD. The probable sequence of events can be summarized as in the flowchart below [Table/Fig-5].

Henna has also been used as a skin marker prior to surgery or interventional procedures for marking stoma sites, aspiration of liver abscess, varicose vein surgery, marking vertebral level in spinal surgery, etc., [13,14]. No adverse reaction was reported, although the authors did caution against using it in Glucose 6 phosphate dehydrogenase deficient patients, owing to the risk of haemolysis [15-17].

Although the practice of using henna for colouring has been used since ages, it is only since late 90's that several papers regarding adverse effects of henna use have been coming up. These side effects are mostly due to PPD and certain other additives which are added to the henna to speed up the colouring process. Although several skin reactions occurring as a consequence of these additives in henna are well known in literature, there are no published reports of such severity of reaction leading to compartment syndrome and endangering a limb. Also, in the presence of a dark coloured background, superficial skin changes were difficult to pick in our case and hence we had to rely on the disproportionate pain, tense swelling and stretch pain to make the diagnosis of ACS. The differential diagnosis included infection and dermatitis. Early fasciotomy led to minimal residual contracture and good overall hand function. The use of silicon loop led to early closure of the fasciotomy wound without the need of skin graft.

#### CONCLUSION

The use of artificial henna leads to many adverse skin reactions. But none is as severe as ACS, because a delay in fasciotomy can endanger the limb as well as life of the patient. It is better to use natural henna instead of synthetic alternatives, as presence of unknown chemicals can increase the risk of adverse events. A prompt and judicious fasciotomy is the only way of achieving a satisfactory outcome. It is a huge diagnostic dilemma as the initial picture might be similar to cellulitis. High index of suspicion in necessary.

## **ACKNOWLEDGEMENTS**

We would like to thank Dr. Alok Sud (Professor of Orthopaedics, LHMC, New Delhi, India) for his guidance.

#### REFERENCES

- [1] McQueen MM, Duckworth AD. The diagnosis of acute compartment syndrome: A review. Eur J Trauma Emerg Surg. 2014;40(5):521-28.
- [2] Hope MJ, McQueen MM. Acute compartment syndrome in the absence of fracture. J Orthop Trauma. 2004;18(4):220-24.
- [3] Wolf R, Wolf D, Matz H, Orion E. Cutaneous reactions to temporary tattoos. Dermatology online journal. 2003;9(1):3.
- Redlick F, DeKoven J. Allergic contact dermatitis to paraphenylendiamine in hair [4] dve after sensitization from black henna tattoos: A report of six cases. Canadian Medical Association Journal. 2007;176(4):445-46.
- [5] Uzuner N, Olmez D, Babayigit A, Vayvada O. Contact dermatitis with henna tattoo. Indian Pediatr. 2009;46(5):423-24.
- Kazandjieva J, Grozdev I, Tsankov N. Temporary henna tattoos. Clinics in [6] dermatology. 2007;25(4):383-87.
- Sidwell RU, Francis ND, Basarab T, Morar N. Vesicular Erythema Multiforme like [7] Reaction to Para Phenylenediamine in a Henna Tattoo. Paediatric dermatology. 2008;25(2):201-04.

- [8] Jung P, Sesztak Greinecker G, Wantke F, Götz M, Jarisch R, Hemmer W. A painful experience: Black henna tattoo causing severe, bullous contact dermatitis. Contact Dermatitis. 2006;54(4):219-20.
- [9] Gunasti S, Aksungur VL. Severe inflammatory and keloidal, allergic reaction due to para-phenylenediamine in temporary tattoos. Indian Journal of Dermatology, Venereology, and Leprology. 2010;76(2):165.
- [10] Taylor RM, Sullivan MP, Mehta S. Acute compartment syndrome: Obtaining diagnosis, providing treatment, and minimizing medicolegal risk. Curr Rev Musculoskelet Med. 2012;5(3):206-13.
- [11] Raza H, Mahapatra A. Acute compartment syndrome in orthopedics: Causes, diagnosis, and management. Adv Orthop. 2015;2015:1-8.
- [12] Mabvuure NT, Malahias M, Hindocha S, Khan W, Juma A. Acute compartment syndrome of the limbs: Current concepts and management. The Open Orthopaedics Journal. 2012;6:535-43.
- Thora A, Bhatnagar N, Tiwari A, Lingaiah P, Rustagi N. Use of henna as a durable [13] preoperative skin marker for accurate localisation of vertebral level in spine surgery. International Journal of Research in Orthopaedics. 2017;3(3).
- Mehendale VG, Chaudhari NC, Shenoy SN, Mehendale AV. Henna as a durable [14] preoperative skin marker. World Journal of Surgery. 2011;35(2):311-15.
- Raupp P, Hassan JA, Varughese M, Kristiansson B. Henna causes life threatening [15] haemolysis in glucose-6-phosphate dehydrogenase deficiency. Arch Dis Child. 2001:85:411-12.
- llkhanipur H, Hakimian N. Henna: A cause of life threatening hemolysis in G6PD-[16] deficient patient. Pak J Med Sci. 2013;29(1) Suppl:429-31.
- [17] Seyedzadeh A, Hemmati M, Gheiny S. Henna - induced severe hemolysis: In Glucose 6 - Phosphate Dehydrogenase Deficiency. Pak J Med Sci. 2007;23( 1):119-21.

#### PARTICULARS OF CONTRIBUTORS:

- Senior Resident, Department of Orthopaedics, Lady Hardinge Medical College, New Delhi, India.
- 2 Junior Resident, Department of Orthopaedics, Lady Hardinge Medical College, New Delhi, India.
- Senior Resident, Department of Orthopaedics, Lady Hardinge Medical College, New Delhi, India. 3.
- Senior Resident, Department of Orthopaedics, All India Institute of Medical Sciences, Chandigarh, India. Senior Resident, Department of Orthopaedics, All India Institute of Medical Sciences, New Delhi, India. 4
- 5.

#### NAME, ADDRESS, E-MAIL ID OF THE CORRESPONDING AUTHOR: Dr. Sahil Gaba

House No. 165, Sector 33 A, Chandigarh, India. E-mail: drsahilgaba@gmail.com

FINANCIAL OR OTHER COMPETING INTERESTS: None.

Date of Submission: Feb 23, 2017 Date of Peer Review: Apr 08, 2017 Date of Acceptance: Apr 10, 2017 Date of Publishing: Jun 01, 2017